## Occurrence of Wilms' tumor in a child with hereditary spherocytosis

Derya Özyörük<sup>1</sup>, Hacı Ahmet Demir<sup>1</sup>, Suna Emir<sup>1</sup>, Esra Karakuş<sup>2</sup>, Bahattin Tunç<sup>1</sup>

<sup>1</sup> Division of Pediatric Oncology, Department of Pediatrics, and <sup>2</sup>Department of Pathology, Ankara Children's Hematology and Oncology Hospital, Ankara, Turkey.

Email: dozyoruk@yahoo.com

Received: 15 July 2014, Revised: 10 October 2014, Accepted: 31 October 2014

SUMMARY: Özyörük D, Demir HA, Emir S, Karakuş E, Tunç B. Occurrence of Wilms' tumor in a child with hereditary spherocytosis. Turk J Pediatr 2015; 57: 206-209.

Hereditary spherocytosis (HS) is the most frequent cause of congenital hemolytic anemia. It is an autosomal dominant genetic disorder characterized by cell membrane abnormalities, specifically in red blood cells. Although the association between benign, borderline and malignant tumors and HS is not clear, various tumors such as splenoma, adrenal myolipoma, pancreatic schwannoma, ganglioneuroma, extramedullary hematopoiesis, myeloproliferative disorders, multiple myeloma, B-cell lymphoma and acute lymphoblastic leukemia have been presented in case reports concerning HS patients. Here we describe a 6-year-old boy with HS who presented with a mass in the left kidney. Tru-cut biopsy revealed Wilms' tumor (WT). To the best of our knowledge, this is the first case of WT associated with HS to be reported in the literature.

Key words: hereditary spherocytosis, malignant tumor, Wilms' tumor.

Hereditary spherocytosis (HS) is the most frequent cause of congenital hemolytic anemia, occurring at a frequency of  $1/5.000^{1,2}$ . It is caused by a defect in the vertical relationship between the membrane skeleton and the lipid bilayer, which arises as a consequence of various deficiencies, primarily in ankyrin, spectrin and band 3 proteins, resulting in the loss of cellular architecture; red blood cells tend to develop spherical features and may subsequently undergo lysis. HS is a heterogeneous group of disorders with regard to clinical severity, protein defects and mode of inheritance<sup>1-4</sup>. Wilms' tumor (WT), or nephroblastoma, an embryonal malignancy of the kidney, is the most common renal tumor of childhood. It usually presents as an abdominal mass in an otherwise apparently healthy child <sup>5</sup>. To the best of our knowledge, HS associated with a malignant tumor has rarely been reported in the literature. We herein present the occurrence of WT in a child with HS.

## Case Report

A 6-year-old male presented to our clinic with

a left renal mass, which had been detected incidentally on abdomen ultrasonography. Abdominal computed tomography (CT) revealed a hypodense mass measuring 120x115x83 mm arising from the upper-middle part of the left kidney and extending into the inguinal area, with necrotic and cystic areas (Fig 1). The patient had a history of hereditary spherocytosis. Family history was unremarkable. The child was pale and had splenomegaly on physical examination. His laboratory findings were as follows: white blood cells  $5.05 \times 10^3/\mu$ l, hemoglobin 8.0 g/dl, platelets 250,000/  $\mu$ l, LDH 1600 IU/L; a peripheral smear showed spherocytes, anisocytosis and polychromasia. Tumor markers were within normal limits. Tru-cut biopsy was performed for differentiation from extramedullary hematopoiesis and/or any other malignancies. Histopathological and immunohistochemical analysis revealed Wilms' tumor (Fig 2). (WT 1 strong positive, CD 99 focal positive, pan-CK weak positive, vimentine focal positive; sinaptophisine, CK 7, NB84, demsin and CD45 were negative). A metastatic workup revealed subpleural parenchymal

nodules measuring 7 and 5 mm on the right lung, and 6 and 7 mm on the left lung on thorax CT (Stage IV). A left nephrectomy was performed after neoadjuvant chemotherapy with vincristine and dactinomycine according to SIOP criteria. After surgery, radiotherapy was administered for local tumor control, together with chemotherapy. After 2 cycles, the patient was in remission. After 4 cycles of chemotherapy, thorax CT revealed metastatic pulmonary nodules, and chemotherapy was switched to carboplatin and etoposide. After one year, imaging investigations showed metastasis to the liver, bone and lung. Topotecane, cyclophoshomide and adriamycine were started, but the patient died with progressive disease in the 20th month of treatment.

## Discussion

Hereditary spherocytosis is an autosomal dominant genetic disorder characterized by cell membrane abnormalities, specifically in red blood cells. However, 25% of cases are found to be sporadic. It has been reported that among the genes that cause deficiency in membrane proteins in HS, the one affecting band 3 is located on chromosome 17q12-q21; that affecting ankyrin 1, on 8p21.1-p11.2; that affecting alpha-spectrin, on 1q21; that affecting band 4.2, on 15q15-q21; and that affecting beta-spectrin, on 14q23-q24<sup>2</sup>.

Although Wilms' tumor is, on the other hand, predominantly a sporadic disease, a genetic predisposition exists in a small number of individuals. Several genes have been implicated in the etiology of these lesions, including the Wilms' tumor 1 (WT1) gene, which is located on the short arm of chromosome 11 (11p13), and the WT 2 gene, which is located on chromosome 11p15<sup>3,5</sup>. In the present case, we were not able to find any genetic abnormalities due to technical limitations. We thought that the occurrence of Wilms' tumor in our patient with hereditary spherocytosis might be a coincidental condition, but so far there has been no case reported in the literature in English that describes an association between hereditary spherocytosis and Wilms' tumor.

Extramedullary hematopoiesis (EMH) is defined as the production of blood components outside the bone marrow. EMH may mimic a solid tumor located on the lymph nodes, kidneys, pleura, mediastinum, adrenal gland and, in particular, the spleen and liver in HS. EMH may occur due to hematogenous spread of hematopoietic stem cells or activation of hematopoietic stem cells in other sites, or as a

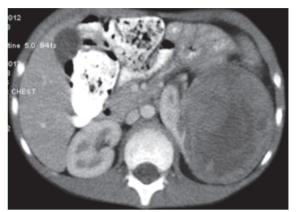

**Fig. 1.** Abdominal computed tomography, showing a large solid mass arising from the upper-middle part of the left kidney and extending into the inguinal area, with necrotic and cystic areas

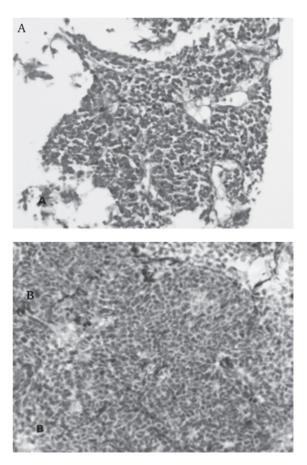

Fig. 2A and B. Histopathologic and immunohistochemical analysis of Wilms' tumor

The Turkish Journal of Pediatrics • March-April 2015

compensatory response to a reduction in blood components in a pathologic condition such as myelofibrosis<sup>6</sup>. In the present case, however, radiologic findings on computed tomography were consistent with Wilms' tumor; tru-cut biopsy was performed to rule out EMH or any other problem related to HS. Histopathologic and immunohistochemical analysis revealed Wilms' tumor. Previously, non-Hodgkin's lymphoma7, acute lymphoblastic leukemia<sup>8,9</sup>, pancreatic schwannoma<sup>10</sup>, ganglioneuroma<sup>11</sup>, hepatoma<sup>12</sup>, myeloproliferative disorders<sup>13</sup>, Bence Jonestype multiple myeloma14, splenoma15, adrenal myolipoma<sup>16</sup>, adenomatous polyposis coli<sup>17</sup> and juvenile polyposis coli<sup>18,19</sup> had been reported in patients with HS.

Because of the scarcity of such cases, no explicit relation between HS and malignancy has yet been reported. It has been suggested that malignancies in HS patients may result from remote ischemic or infectious/inflammatory insults<sup>15</sup> or hematopoietic stimulation<sup>16</sup>. One author speculated that lymphoma may develop due to chronic stimulation as a result of hemolysis<sup>7</sup>. As cases of malignant and borderline benign diseases associated with HS are reported at an increasing rate, it is hoped that possible mechanisms may be elucidated by means of molecular and cytogenetic investigation<sup>11</sup>.

Relapsed Wilms' tumor is often related to a poor outcome, and for patients who are burdened with various adverse prognostic factors, event-free survival is less than 15%. High-dose chemotherapy followed by autologous hematopoietic stem cell rescue has been used in small numbers of patients worldwide, and promising results have been reported<sup>20</sup>. It has also been reported that HS in itself is not a contraindication for either donor or recipient in the matched sibling transplant setting<sup>21</sup>. Our case relapsed during chemotherapy, but autologous hematopoietic stem cell rescue could not be performed.

In conclusion, although the occurrence of tumorigenesis in our patient may have been a coincidence, this is nonetheless the first case of Wilms' tumor associated with hereditary spherocytosis to be reported in the literature.

## REFERENCES

- Hassoun H, Palek J. Hereditary spherocytosis: a review of the clinical and molecular aspects of the disease. Blood Rev 1996; 10: 129-147.
- 2. An X, Mohandas N. Disorders of red cell membrane. Br J Haematol 2008; 141: 367-375.
- 3. Eber SW, Armbrust R, Schröter W. Variable clinical severity of hereditary spherocytosis: relation to erythrocytic spectrin concentration, osmotic fragility, and autohemolysis. J Pediatr 1998; 117: 409-416.
- 4. Tse WT, Lux SE. Red blood cell membrane disorders. Br J Haematol 1999; 104: 2-13.
- Gommersall LM, Arya M, Mushtaq I, Duffy P. Current challenges in Wilms' tumor management. Nat Clin Pract Onco 2005; 2: 298-304.
- Smith J, Rahilly M, Davidson K. Extramedullary haematopoiesis secondary to hereditary spherocytosis. Br J Haematol 2011; 154: 543
- Arisawa K, Morita S, Kojima H, et al. [Hereditary spherocytosis associated with non-Hodgkin's lymphoma in the spleen]. [Article in Japanese] Rinsho Ketsueki 1994; 35: 871-875.
- Ishida Y, Niino M, Matsuda H, Bandou S. [Hereditary spherocytosis presenting with acute lymphoblastic leukemia]. [Article in Japanese] Rinsho Ketsueki 1987; 28: 402-407.
- Martinez-Climent JA, López-Andreu JA, Ferris-Tortajada J, Pérez-Sirvent ML, Castel-Sanchez V. Acute lymphoblastic leukaemia in a child with hereditary spherocytosis. Eur J Pediatr 1995; 154: 753-754.
- Saito A, Shimada N, Niiya M, et al. [A case of pancreatic schwannoma with hereditary.spherocytosis]. [Article in Japanese] Nihon Shokakibyo Gakkai Zasshi 2005; 102: 605-611.
- 11. Demir HA, Ozdel S, Kaçar A, Senel E, Emir S, Tunç B. Ganglioneuroma in a child with hereditary spherocytosis. Turk J Pediatr 2012; 54: 187-190.
- 12. Takegoshi T, Nishino T, Tanino M, Nonokura A, Ohta G. An autopsy case of hemochromatosis and hepatoma combined with hereditary spherocytosis. Jpn J Med 1984; 23: 48-52.
- 13. Conti JA, Howard LM. Hereditary spherocytosis and hematologic malignancy. N J Med 1994; 91: 95-97.
- Hattori Y, Harada K. [Hereditary spherocytosis associated with Bence Jones type multiple myeloma: a case report]. [Article in Japanese] Rinsho Ketsueki 1988; 29: 254-257.
- Abramowsky C, Alvarado C, Wyly JB, Ricketts R. "Hamartoma" of the spleen (splenoma) in children. Pediatr Dev Pathol 2004; 7: 231-236.
- Sekido N, Kawai K, Takeshima H, Uchida K, Akaza H, Koiso K. Adrenal myelolipoma associated with hereditary spherocytosis. Int J Urol 1996; 3: 61-63.
- Hirata K, Matsumoto K, Gondo K, et al. Association of hereditary spherocytosis with familial adenomatous polyposis in a pedigree: a new syndrome or coincidence? J Gastroenterol 2003; 38: 79-81.

- Agnifili A, Carducci G, Gola P, et al. [Juvenile polyposis coli associated with hereditary spherocytosis]. [Article in Italian] Minerva Chir 1998; 53: 811-817.
- 19. Agnifili A, Verzaro R, Marino M, et al. Juvenile polyposis coli and associated anomalies. Review of the literature and report of a case associated with hereditary spherocytosis. Ital J Gastroenterol Hepatol 1997; 29: 186-190.
- Dallorso S, Dini G, Faraci M, Spreafico F. SCT for Wilms' tumour. Bone Marrow Transplant 2008; 41: S128–S130.
- 21. White B, Leong KW, Crotty GM, McCann SR. Hereditary spherocytosis: implications in bone marrow transplantation. Bone Marrow Transplant 1998; 21: 215.