Tympanic membrane cholesteatoma: a rare finding

Sinan Atmaca, Ender Seçkin, Mehmet Koyuncu

Department of Otolaryngology and Head and Neck Surgery, Ondokuz Mayıs University Faculty of Medicine, Samsun, Turkey

SUMMARY: Atmaca S, Seçkin E, Koyuncu M. Tympanic membrane cholesteatoma: a rare finding. Turk J Pediatr 2010; 52: 309-311.

We report a rare finding of tympanic membrane cholesteatoma in a twoyear-old girl.

Tympanic membrane cholesteatoma without trauma or surgery to the ear is a rare entity, with few cases documented in the literature. The exact etiology of this lesion is still unclear. The presentation, clinical course and management are discussed.

A whitish spot on the tympanic membrane should raise suspicion for cholesteatoma. Early diagnosis and treatment are imperative to allow an easy removal and avoid middle ear involvement.

Key words: cholesteatoma, tympanic membrane, congenital.

Congenital cholesteatoma was first described by House¹ in 1953. Derlacki and Clemis² proposed the clinical criteria to establish the diagnosis of middle ear (ME) congenital cholesteatoma, which were later revised by Levenson et al.³ (Table I). The incidence of congenital cholesteatoma of the ME comprises 2% to 5% of all cholesteatomas⁴⁻⁶. Congenital cholesteatomas arising from the tympanic membrane (TM) are even less common^{4,6-11}. Although the number of studies regarding congenital cholesteatoma of the ME has increased over the years, there are few reports on TM cholesteatoma.4,6-13 Cholesteatoma should be considered in the differential diagnosis of white TM lesion^{4,6,7,10,12,14,15}. Early treatment is essential to avoid progressive

Table I. Criteria for	Definition of Congenital
Cholesteatomas	by Levenson et al. ³

White mass medial to a normal intact tympanic membrane

Normal pars flaccida and pars tensa

No history of otorrhea or perforation

No prior otologic procedures

Exclusion of canal atresia and intramembranous and giant cholesteatoma

Prior bouts of otitis media are not grounds for exclusion

destruction^{4-6,8-10,12,15,16}. We present a two-yearold girl with left TM cholesteatoma located in the posterior-inferior quadrant.

Case Report

A two-year-old girl was referred to our outpatient department by her pediatrician for further investigation of the whitish spot on the left TM. Otomicroscopic examination revealed the presence of a white pearl, measuring 2 mm in diameter, located at the posterior-inferior quadrant of the TM (Fig. 1). The parents denied history of otitis media, ear trauma, otorrhea, or prior otologic surgery. Tympanograms were A type with intact acoustic reflexes bilaterally, and the parents believed she was responding appropriately to sound stimuli. A high resolution computed tomography of the temporal bones showed a round-shaped tissue located inside the TM without involvement of the ossicles or the ME space. Surgery was performed through a transcanal approach, and the cholesteatoma pearl was peeled off from the TM (Fig. 2). After removal, the fibrous layer of the TM was intact and no further action was taken. Histopathology confirmed a cholesteatoma. At the three-month followup, otoscopic examination was normal with no signs of recurrence, and the tympanogram was type A as well.

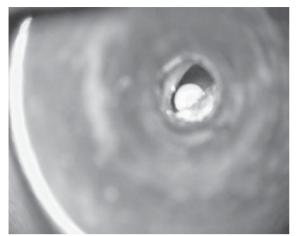

Fig 1. White pearl located at the posteriorinferior quadrant of the left tympanic membrane.

Discussion

Congenital cholesteatoma is now a relatively common diagnosis due to the recognition of the disease by otolaryngologists and pediatricians, but congenital cholesteatoma arising from the TM is very uncommon⁴⁻¹¹. There are several theories as to the pathophysiology of congenital cholesteatomas. The "epithelial rest" theory postulates that persistence of epidermoid formations, derived from the first branchial groove, at the junction of the Eustachian tube



Fig. 2. White pearl measuring 2 mm in diameter after removal.

and ME, results in congenital cholesteatomas⁵⁻ ^{7,9-12,16,17}. The "metaplasia" theory supports transformation of inflamed ME mucosa into stratified squamous epithelium^{4-6,9,17,18}. These two theories may explain the formation of congenital cholesteatomas of the ME, but the origin of the TM cholesteatomas may be best explained by Ruedi's¹⁹ theory. He postulated that small inflammatory injuries to the TM in utero produce small perforations in the epithelium, through which the squamous epithelial basal layer proliferates into protruding cones¹⁹. These cones could then form TM cholesteatomas if retained within an intact TM. Our case also supports Ruedi's theory with the involvement of the epithelial layer of the TM with an intact fibrous layer. Tympanoplasty with an overlay or a combined overlay-underlay technique can be an important source of acquired TM cholesteatoma^{11,13}. A whitish spot on the TM should raise suspicion for cholesteatoma^{4,6,7,1} 0,12,14,15. Otomicroscopy is the gold standard for differentiating TM cholesteatoma from tympanosclerosis^{6,10}. Surgery is mandatory because these lesions may potentially involve the ossicles and ME^{4-6,8-10,12,15,16}. In our case, early diagnosis and treatment before violation of the fibrous layer provided easy removal of the disease and avoided a myringoplasty with grafting.

REFERENCES

- 1. House HP. An apparent primary cholesteatoma. A case report. Laryngoscope 1953; 63: 712-713.
- 2. Derlacki EL, Clemis JD. Congenital cholesteatoma of the middle ear and mastoid. Ann Otol Rhinol Laryngol 1965; 74: 706-727.
- Levenson M, Michaels L, Parisier S. Congenital cholesteatomas of the middle ear in children: origin and management. Otolaryngol Clin North Am 1989; 22: 941-954.
- Kim SA, Haupert MS. Congenital cholesteatoma of the tympanic membrane. Otolaryngol Head Neck Surg 2002; 127: 359-360.
- 5. Bennet M, Warren F, Jackson GC, Kaylie D. Congenital cholesteatoma: theories, facts and 53 patients. Otolaryngol Clin North Am 2006; 39: 1081-1094.
- Reddy CE, Goodyear P, Ghosh S, Lesser T. Intratympanic membrane cholesteatoma: a rare incidental finding. Eur Arch Otorhinolaryngol 2006; 263: 1061-1064.
- 7. Murphy GC, March AR. Tympanic membrane cholesteatoma. Otolaryngol Head Neck Surg 2008; 138: 686-687.
- Suzuki T, Nin F, Hasegawa T, et al. Congenital cholesteatoma in the tympanic membrane. Int J Pediatr J Otorhinolaryngol Extra 2007; 2: 48-50.

- 9. Weber PC, Adkins WY. Congenital cholesteatomas in the tympanic membrane. Laryngoscope 1997; 107: 1181-1184.
- Pasanisi E, Bacciu A, Vincenti V, Bacciu S. Congenital cholesteatoma of the tympanic membrane. Int J Pediatr Otorhinolaryngol 2001; 61: 167-171.
- 11. Rappaport JM, Browning S, Davis NL. Intratympanic cholesteatoma. J Otolaryngol 1999; 28: 357-361.
- Jaisinghani VJ, Paparella MM, Schachern PA. Silent intratympanic membrane cholesteatoma. Laryngoscope 1998; 108: 1185-1189.
- Nejadkazem M, Totonchi J, Naderpour M, Lenarz M. Intratympanic membrane cholesteatoma after tympanoplasty with the underlay technique. Arch Otolaryngol Head Neck Surg 2008; 134: 501-502.
- Kojima H, Tanaka Y, Shiwa M, Sakurai Y, Moriyama H. Congenital cholesteatoma clinical features and surgical results. Am J Otolaryngol 2006; 27: 299-305.
- Kazahaya K, Potsic WP. Congenital cholesteatoma. Curr Opin Otolaryngol Head Neck Surg 2004; 12: 398-403.

- A Rare Finding of Tympanic Membrane Cholesteatoma 311
- Michaels L. Origin of congenital cholesteatoma from a normally occurring epidermoid rest in the developing middle ear. Int J Pediatr Otorhinolaryngol 1988; 15: 51-65.
- 17. Potsic WP, Korman SB, Samadi DS, Wetmore RF. Congenital cholesteatoma: 20 years' experience at the children's hospital of Philadelphia. Otolaryngol Head Neck Surg 2002; 126: 409-414.
- Sade J, Babiacki A, Pinkus G. The metaplastic and congenital origin of cholesteatoma. Acta Otolaryngol 1983; 96: 119-129.
- Ruedi L. Cholesteatoma formation in the middle ear in animal experiments. Acta Otolaryngol 1959; 50: 233-242.